



Colombian Journal of Anesthesiology

Revista Colombiana de Anestesiología

www.revcolanest.com.co



CASE REPORT

Case report

Scimitar syndrome and anesthetic implications[☆]



Ana María Luna-Durán^a, Gina González-Serrano^b, Piedad Echeverry^{c,*}

^a Anesthesiologist, Hospital Militar Central, Bogotá, Colombia

^b Anesthesiologist, Hospital Universitario de La Samaritana, Bogotá, Colombia

^c Pediatric Anesthesiologist, Coordinator of the Pediatric Anesthesia Committee, Sociedad Colombiana de Anestesiología y Reanimación (S.C.A.R.E.), Anesthesiologist, Instituto de Ortopedia Infantil Roosevelt, Bogotá, Colombia

ARTICLE INFO

Article history:

Received 15 July 2014

Accepted 2 March 2015

Available online 18 May 2015

Keywords:

Hypertension, Pulmonary
Pneumonia
Intubation
Child
Anesthesia

ABSTRACT

We present a clinical case report of a child with scimitar syndrome and a review of the literature in order to describe the main surgical and anesthetic implications of these patients. Child, 4 months old, weight 4700 g, diagnosed with pneumonia and left lobar emphysema requires mechanical intubation and ICU care. The associated diagnoses are failed extubation, severe pulmonary hypertension and scimitar syndrome confirmed with echocardiography. He was scheduled for pulmonary lobectomy. His mother signed an informed consent authorization for anesthesia and surgery. The child entered surgery, intravenous anesthetic induction was performed and a central venous catheter, an arterial line, urinary catheter and pre- and post-ductal pulse oximeters were inserted. He required vasopressor support with dopamine and transfusion of red blood cells. No adverse events during surgery. At the end of the surgery he was carried back to pediatric ICU and intubated with a chest tube. Extubation was successfully performed 2 days later with favorable progress. Scimitar syndrome is characterized by an anomalous right pulmonary venous return associated with congenital heart disease and pulmonary malformations. It has a low prevalence in the population but a very high perioperative morbidity and mortality, especially in children. With this report we present the main standards and practices for anesthetic management, monitoring and hemodynamic goals with these patients.

© 2015 Sociedad Colombiana de Anestesiología y Reanimación. Published by Elsevier España, S.L.U. All rights reserved.

[☆] Please cite this article as: Luna-Durán AM, González-Serrano G, Echeverry P. Implicaciones anestésicas del Síndrome de Cimitarra para cirugía no cardíaca. Rev Colomb Anestesiología. 2015;43:245-249.

* Corresponding author at: Avenida Circunvalar (4 este) No. 17-50, Bogotá, Colombia.
E-mail address: echeverrypiEDAD@hotmail.com (P. Echeverry).

Implicaciones anestésicas del Síndrome de Cimitarra para cirugía no cardiaca

R E S U M E N

Palabras clave:

Hipertensión pulmonar
Neumonía
Intubación
Niño
Anestesia

Se presenta un reporte de caso clínico de un niño con Síndrome de Cimitarra y revisión de la literatura existente con el fin de describir las principales implicaciones quirúrgicas y anestésicas de estos pacientes. Niño de 4 meses de edad, peso de 4700 grs. Ingresó por cuadro de neumonía con enfisema lobar izquierdo que requirió intubación mecánica y manejo en la Unidad de Cuidados Intensivos. Los diagnósticos asociados son extubación fallida, hipertensión pulmonar severa y Síndrome de Cimitarra confirmada por ecocardiografía. Es programado para lobectomía pulmonar izquierda. La madre firmó consentimiento informado para la anestesia y para la cirugía. Ingresa a cirugía; se realiza inducción anestésica intravenosa y se coloca cateter venoso central, línea arterial, sonda vesical y pulsoxímetros pre y posductal. Requirió soporte vaopresor con dopamina y transfusión de glóbulos rojos. No eventos adversos durante la cirugía, se lleva de nuevo a la UCI pediátrica intubado, con tubo a torax y se logra extubar dos días después con evolución favorable. El Síndrome de Cimitarra se caracteriza por un drenaje venoso pulmonar anómalo derecho asociado a cardiopatías congénitas y malformaciones pulmonares. Tiene una prevalencia baja dentro de la población pero una morbimortalidad perioperatoria muy alta sobretodo en niños. Con este reporte se presentan unas pautas concretas y prácticas para el manejo anestésico, la monitorización y las metas hemodinámicas de estos pacientes.

© 2015 Sociedad Colombiana de Anestesiología y Reanimación. Publicado por Elsevier España, S.L.U. Todos los derechos reservados.

Introduction

Scimitar syndrome belongs to the group of venolobar syndromes associated with pulmonary sequestration and congenital heart anomalies¹. It has a low incidence of 1–5 per 100 000 births². It is characterized an anomalous right pulmonary venous return and cardiovascular compromise³. Its presentation in childhood requires early surgical interventions to correct the illness. The goal of this case report is to review the literature addressing this type of anomalies to describe the main goals for anesthetic management and to achieve good perioperative results.

Case report

Boy of 4 months of age, 4700 g, with diagnoses of pneumonia and left congenital lobar emphysema with collapse in the right lung.

That patient is on mechanical ventilation with a previous failed extubation, severe pulmonary hypertension (PSP 52 mmHG), and a diagnosis of scimitar syndrome by echocardiography. The results of the paraclinical tests are described in Table 1.

The patient was scheduled for upper left lobectomy for the resection of the area of the lung with emphysema. The mother signed an informed consent form for anesthesia and surgery (Fig. 1).

Monitoring was carried out with an external left jugular venous catheter, a posterior tibial arterial line, an

electrocardiogram, preductal and postductal pulsoximeters, capnography, a urinary catheter, and esophageal temperature.

The induction of anesthesia was performed with 50 mcg of fentanyl and 20 mg of propofol. For the maintenance of anesthesia, 0.3 mcg/kg/min of remifentanyl and 1 MAC sevoflurane were administered. The mechanical ventilation was controlled by pressure, with low pressures and volumes and FIO₂ at 80% to maintain capnography (30–36 mmHg) and oximetry (90–93) within the normal ranges.

During surgery hypotension was presented, which required the administration of dopamine at 5 mcg/kg/min. Intraoperative hemoglobin was 8.7 mg/dl, so 70 cc of red blood cells were transfused. No adverse events were presented during surgery. The postoperative radiograph of the chest shows improvement in the expansion of the right lung, see Fig. 2.

The patient was transferred to the intensive care unit with ventilatory and vasopressor support under sedation analgesia. He was extubated 2 days later with a satisfactory evolution.

Discussion

Scimitar syndrome is a rare congenital disease. The largest series of cases reported to date describe 44 cases in adult patients³ and 16 in children⁴. The prevalence in the general population is low, which reflects the perioperative challenge associated with these patients and the importance of understanding the anesthetic implications due to its high perioperative mortality rate^{1,2}.

The first case was reported in 1836 by a Doctor Cooper, who gave it its name because of the image as shown on a chest X-ray: long and curved on the right edge of the heart, which

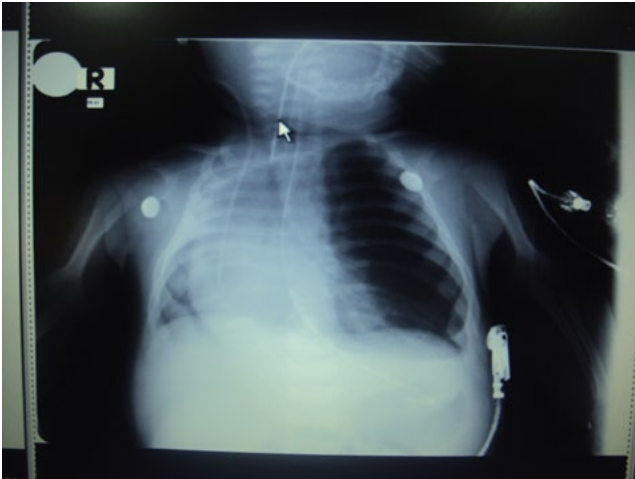

Fig. 1 – Patient's chest radiograph before entering surgery.
Source: authors.

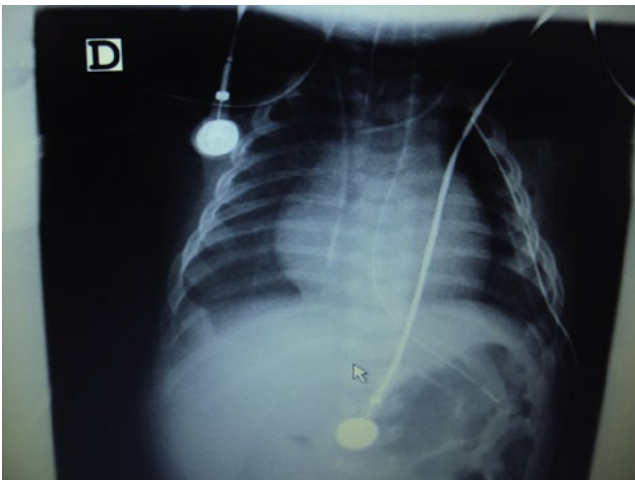

Fig. 2 – Postoperative chest radiograph showing expansion of the right lung.
Source: authors.

Table 1 – Results of paraclinical tests.

Test	Result
Echocardiogram	Right aortic arch, patent ductus arteriosus with hemodynamic repercussions, ejection fraction of 70%, pulmonary hypertension with pulmonary artery systolic blood pressure at 52 mmHg, dextroposition of the heart and anomalous pulmonary venous return.
Chest radiograph	Overexpansion of the left lung associated with dextroposition and complete collapse of the right lung.

Source: authors.

corresponds to the anomalous venous return from the right lung in the right atrium or vena cava, similar in shape to the scimitar blade that originated in Persia^{2,5,6}, see Fig. 3.

This syndrome represents 4% of anomalous pulmonary venous returns. It is associated with alterations in pulmonary arterial supply, right pulmonary hypoplasia, and hypoplasia of the right bronchus and right pulmonary artery^{4,5,7}. The most frequent heart alterations are the dextroposition of the heart with displacement of the mediastinum, absence of the pericardium and other malformations, such as atrial septal defect (60–70%) or ventricular septal defect, coarctation of the aorta, and tetralogy of Fallot in 25% of cases^{3,6,7}.

Two types of presentation have been described: adult and pediatric. In adults, the effects of the short circuit are low, without pulmonary hypertension in 77% of cases, or with slight hypertension in 23%. Usually, treatment is not required. However, when the syndrome appears in the neonatal period, it presents as heart or respiratory failure secondary to pulmonary hypertension and generally requires surgery. The prognosis depends on the severity of the associated anomalies, on the management of the pulmonary hypertension, and on the clinical condition of the child⁸.

These patients may present recurrent respiratory infections and respiratory failure, depending on the degree of pulmonary hypoplasia. In addition, it may appear with hemoptysis or as an incidental finding, as in adults^{5,9}. Children

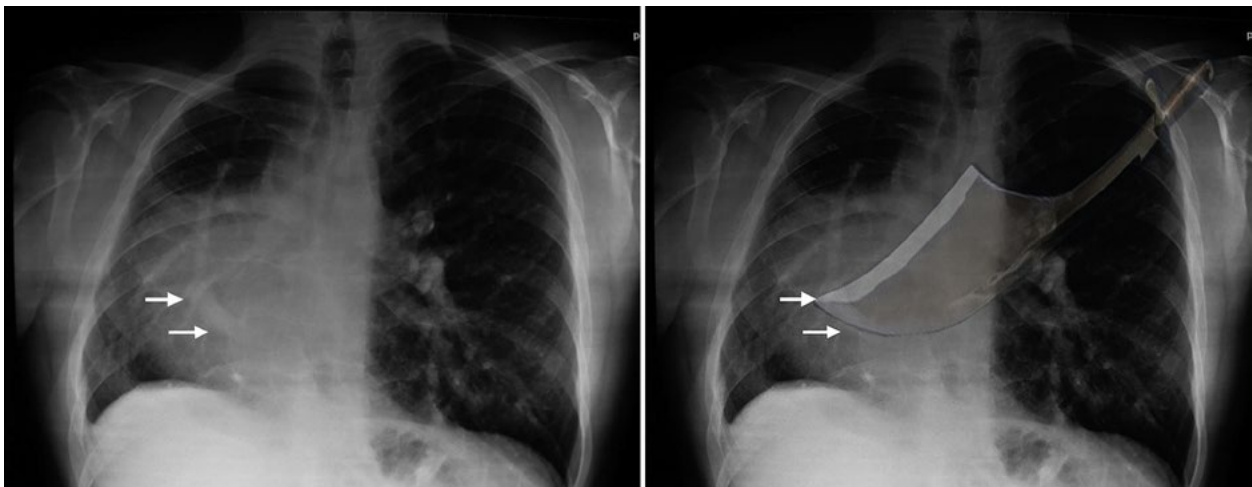

Fig. 3 – The scimitar sign in the pulmonary radiograph.

Source: authors.

with symptoms of cardiac arrest due to pulmonary hypertension have a poor prognosis¹.

The pulmonary hypertension is caused by a short circuit, from left to right, through the anomalous circulation in the right lung, which, when associated with pulmonary hypoplasia and anomalous pulmonary return, increases the pressure in the right cavities. The pulmonary hypoplasia increases the intrapulmonary short circuit which, associated with the stricture of the pulmonary vein and other congenital malformations, produces persistent pulmonary hypertension^{10,11}. In the physical examination, movement of heart sounds to the right and heart murmurs can be found, and pulmonary auscultation can be normal or reduced.

Diagnosis is performed with an echocardiogram showing the scimitar vein in 70% of cases. It has greater sensitivity in sever cases of the syndrome and shows associated cardiac alterations³. Three-dimensional tomography or cardiac magnetic resonance imaging are fundamental for visualizing the anomalous pulmonary vein and clarifying the patient's anatomy¹². Cardiac catheterization and angiography confirm the diagnosis, giving detailed information about the patient's anatomy and the severity of the pulmonary hypertension. They are useful for surgical planning¹¹⁻¹³.

Treatment depends on age and symptomatology. In newborns, it starts with management of the pulmonary hypertension. Surgery is recommended in patients with persistent heart failure, recurrent infectious diseases, or refractory pulmonary hypertension².

Cases that present pulmonary sequestration require lobectomies and interruption of the anomalous systemic flow through embolization or direct ligation, as well as the closure of the septal defects¹.

The prognosis is good when the pulmonary hypertension is slight or disappears. Anomalous arterial supply, the severe obstruction of the pulmonary veins, and congenital cardiopathies are associated with poor prognoses³⁻⁵.

Anesthetic implications

A comprehensive assessment of the patient, with emphasis in heart and respiratory function should be performed. Pre-surgical examinations that may be required, including: CBC, arterial blood gas, blood typing, chest radiograph, and echocardiogram.

Having a reserve of red blood cells is necessary in the intensive post-operative care unit. The most important anesthetic implications are related to the presence of intracardiac short circuits and pulmonary hypertension, for which the patient's conditions before surgery should be optimized.

Surgical monitoring is performed with electrocardiograms and measurements of invasive blood pressure, preductal and postductal oxygen saturation, urinary catheter, capnography, temperature, and a central venous catheter.

The airway should be secured with a tracheal tube. Selective pulmonary intubation is not necessary, since the patients tend to have pulmonary hypoplasia and present ventilation predominantly with the healthy lung. This improves the surgical field. Pressure-controlled mechanical ventilation, to avoid barotraumas or volutrauma, is recommended¹⁴. Low

volumes (<8 ml/kg) and plateau pressure <30 cm H₂O are recommended.

The risk of cardiac arrest, death, and pulmonary hypertensive crisis is greater in patients with heart failure. The causes of the pulmonary hypertensive crisis should be corrected, including: hypoxia, hypercapnia, metabolic acidosis, hypothermia, pain, and any stimulus of the sympathetic nervous system¹⁵.

The anesthetic goals included maintaining an appropriate anesthetic plan, guaranteeing appropriate analgesia, avoiding the increase in pulmonary arterial pressure, and optimizing heart function with normal systemic blood pressure for the age, intubation, and hemodynamic stability. Intravenous induction agents (midazolam, ketamine, propofol) with an opioid (fentanyl or remifentanyl) and a non-depolarizing muscle relaxant can be used. The goal is to avoid hypotension with the administration of bolus injections. Inhalatory induction is less effective due to the pulmonary hypoplasia and may produce greater myocardial depression. Anesthetic maintenance can be conducted with inhaled agents and a continuous infusion of opioids¹⁵.

In the case of pulmonary hypertensive crisis, pulmonary vascular resistance must be reduced, an adequate cardiac output maintained, and the stimulus that triggered the crisis removed^{16,17}. Management of pulmonary hypertension is performed with slight hyperventilation with 100% oxygen, by correcting metabolic and respiratory acidosis, by using selective pulmonary vasodilators like inhaled nitric oxide, by correcting hypotension and low output (norepinephrine, dopamine, or epinephrine) and by using inodilators like dobutamine or milrinone¹⁵⁻¹⁸.

Intravenous analgesia based on opioids or regional analgesic techniques that do not compromise hemodynamic conditions are recommended.

Conclusion

Scimitar syndrome is a rare disorder that is associated with a range of congenital cardiac and pulmonary anomalies. The management of the patients should be individualized and defined by a multidisciplinary team. The anesthetic considerations should be focused on the management of the pulmonary hypertension, hemodynamic goals, and postoperative analgesia.

Conflicts of interest

The authors have no conflict of interests to declare.

Ethical disclosures

Protection of human and animal subjects. The authors declare that no experiments were performed on humans or animals for this study.

Confidentiality of data. The authors declare that they have followed the protocols of their work center on the publication of patient data.

Right to privacy and informed consent. The authors have obtained the written informed consent of the patients or subjects mentioned in the article. The corresponding author is in possession of this document.

Funding

The authors did not receive sponsorship to undertake this article.

REFERENCES

1. Kahrom M, Kahrom H. Scimitar syndrome and evolution of managements. *Pan Afr Med J.* 2009;3:20.
2. Wang CC, Wu ET, Chen SJ, Lu F, Huang SC, Wang JK, et al. Scimitar syndrome: incidence, treatment, and prognosis. *Eur J Pediatr.* 2008;167:155-60.
3. Vida VL, Padrini M, Boccuzzo G, Agnoletti G, Bondanza S, Butera G, et al. Historia natural y evolución clínica de los pacientes con síndrome de la cimitarra «no corregido». *Rev Esp Cardiol.* 2013;66:556-60.
4. Al Rukban H, Al Ghaihab M, Tamimi O, Al-Saleh S. Clinical spectrum of infantile scimitar syndrome: a tertiary center experience. *Ann Pediatr Cardiol.* 2014;7:29-33.
5. Vida VL, Padalino MA, Boccuzzo G, Tarja E, Berggren H, Carrel T, et al. Scimitar syndrome: a European Congenital Heart Surgeons Association (ECHSA) multicentric study. *Circulation.* 2010;122:1159-66.
6. Méndez E, Zamora J, Zeledón F, Induni E. Tratamiento quirúrgico innovador del drenaje venoso pulmonar anómalo parcial. *Rev Costarric Cardiol.* 2004;6:41-5.
7. Brizuela YS, Bechara JK, Jamaica L, Dies P, Motiño L. Síndrome de la cimitarra: un caso interesante. *Bol Med Hosp Infant Mex.* 2011;68:451-4.
8. Demir E, Aşkin M, Midyat L, Gülen F, Ulger Z, Tanaç R, et al. Scimitar syndrome associated with partial anomalous pulmonary venous draining into superior vena cava. *Eur J Pediatr.* 2010;169:1263-5.
9. Gudjonsson U, Brown JW. Scimitar syndrome. *Semin Thorac Cardiovasc Surg Pediatr Card Surg Annu.* 2006:56-62.
10. Holt PD, Berdon WE, Marans Z, Griffiths S, Hsu D. Scimitar vein draining to the left atrium and a historical review of the scimitar syndrome. *Pediatr Radiol.* 2004;34:409-13.
11. Korkmaz AA, Yildiz CE, Onan B, Guden M, Cetin G, Babaoglu K. Scimitar syndrome: a complex form of anomalous pulmonary venous return. *J Card Surg.* 2011;26:529-34.
12. Karthekeyan RB, Yachendra, Kumar SM, Rao S, Vakamudi M, Komarakshi B, et al. Pneumonectomy in scimitar syndrome – is it correct? *Ind J Thorac Cardiovasc Surg.* 2008;24:176-9.
13. Kotecha MK, Krishnamanohar SR, Kumar RS. Scimitar syndrome with right hemianomalous pulmonary venous drainage into superior vena cava/right atrium junction. *Congenit Heart Dis.* 2012;7:62-5.
14. Golianu B, Hammer GB. Pediatric thoracic anesthesia. *Curr Opin Anaesthesiol.* 2005;18:5-11.
15. Friesen RH, Williams GD. Anesthetic management of children with pulmonary arterial hypertension. *Paediatr Anaesth.* 2008;18:208-16.
16. Abman SH. Pulmonary hypertension in children: a historical overview. *Pediatr Crit Care Med.* 2010;11:S4-9.
17. Carmosino MJ, Friesen RH, Doran A, Ivy DD. Perioperative complications in children with pulmonary hypertension undergoing noncardiac surgery or cardiac catheterization. *Anesth Analg.* 2007;104:521-7.
18. Shukla AC, Almodovar MC. Anesthesia considerations for children with pulmonary hypertension. *Pediatr Crit Care Med.* 2010;11:S70-3.