

Experience in the Use of Video Capsule Endoscopy in Patients with Unexplained Iron Deficiency Anemia

Rosangela Ramírez-Barranco^{1*}, Valeria A. Costa², Reinaldo A. Rincón³

OPEN ACCESS

Citation:

Ramírez-Barranco R, Costa V, Rincón R. Experience in the Use of Video Capsule Endoscopy in Patients with Unexplained Iron Deficiency Anemia. *Rev Colomb Gastroenterol.* 2022;37(1):33-40. <https://doi.org/10.22516/25007440.736>

¹ Internist, specialist in Gastroenterology and Gastrointestinal Endoscopy, Pontificia Universidad Javeriana, Bogotá, Colombia.

² Internist, specialist in Gastroenterology and Gastrointestinal Endoscopy, Clínica La Colina and Clínica Palermo. Graduated from the Pontificia Universidad Javeriana, Bogotá, Colombia.

³ Internist, specialist in Gastroenterology and Gastrointestinal Endoscopy, Hospital Universitario San Ignacio. Professor Ad Honorem, Pontificia Universidad Javeriana, Bogotá, Colombia.

*Correspondence: Rosangela Ramírez-Barranco. rosangelaramirez@gmail.com

Received: 16/03/2021

Accepted: 15/09/2021



Abstract

Introduction: The prevalence of iron deficiency anemia in developed countries has been estimated between 2-5 %, associated with high morbidity and mortality. Etiological identification is sometimes difficult and requires diagnostic methods, such as video capsule endoscopy (VCE). **Aim:** This study intends to characterize the findings of this technique in patients with unexplained iron deficiency anemia. **Materials and methods:** Descriptive observational retrospective study. We describe the VCE findings (PillCamSB2-SB3) in all patients seen between 2011 and 2019. The findings were interpreted according to the Saurin classification: normal (P0), uncertain potential (P1), and high bleeding potential (P2). **Results:** Of the 490 VCEs performed during the study period, 155 indicated iron deficiency anemia; 106 were women (68.4 %), and the mean age was 57.1 ± 16.6 years. The main comorbidities were cardiovascular in 23 (18.3 %) and arterial hypertension in 16 (12.6 %). Antiplatelets were present in 18 (15.4 %) and anticoagulants in six (5.1 %). Small bowel lesions were vascular in 44 studies (28.4 %), inflammatory in 33 (21.2 %), and neoplastic in seven (4.5 %). Angiectasias were the most frequent lesions in 33 cases (21.3 %). P2 lesions were present in 53 VCEs (34.2 %). **Conclusions:** VCE is helpful in the study of iron deficiency anemia and helps detect positive findings in the midgut in three out of four patients for which it is indicated. The most frequent significant P2 lesions were vascular. These findings allow providing adequate treatment.

Keywords

Capsule endoscopy, small intestine lesions, angiectasias, iron deficiency anemia.

INTRODUCTION

Iron-deficiency anemia occurs in 2% to 5% of adult men and postmenopausal women in developed countries and is the presenting complaint in 4% to 13% of patients in the European community. The leading cause of anemia in premenopausal women is menstrual bleeding, while in postmenopausal women and adult men, it is of gastrointestinal origin⁽¹⁾. According to the World Health Organization (WHO), anemia is a hemoglobin level below 13 g/dL in

men and 12 g/dL in non-pregnant women over 15 years of age. It is regarded as an iron deficiency when ferritin levels are less than 15 µg/L; if an inflammatory disease coexists, a level of less than 50 µg/L⁽²⁾ is considered.

Chronic occult blood loss from the gastrointestinal tract is widely accepted as the main cause of iron deficiency anemia. It can be evaluated by conventional endoscopic methods, such as esophagogastroduodenoscopy and colonoscopy. However, in about 30% of patients with iron-deficiency anemia, its cause is not explained after these studies.

In 5% of patients with overt gastrointestinal bleeding, no lesions are identified with these endoscopic diagnostic studies, thus requiring an examination of small bowel lesions with diagnostic methods, such as video capsule endoscopy (VCE)^(3,4) and single- or double-balloon enteroscopy⁽⁵⁾. These two studies have similar performance and findings (70.5% vs. 69.6%; $p = 0.9$), if a complete enteroscopy is achieved^(6,7). The agreement between VCE and enteroscopy can also vary depending on the type of lesion found, with good agreement for inflammatory lesions $Ik = 0.71$ (95% CI 0.52-0.91) and moderate agreement for angiectasias, $Ik = 0.45$ (95% CI 0.25-0.65) and tumors, $Ik = 0.40$ (95% CI 0.12-0.68)⁽⁸⁾.

VCE is considered the preferred method by patients and clinicians because it is non-invasive. Enteroscopy is more invasive and has more adverse effects, with complications inherent to the procedure or anesthesia^(9,10). The main complication of VCE is retention in the small bowel, defined as the permanence of the device in the gastrointestinal tract for more than 15 days⁽¹¹⁾. This paper aims to characterize lesions in the small bowel related to the diagnosis of unexplained iron-deficiency anemia.

Different series have assessed the diagnostic performance of VCE in obscure gastrointestinal bleeding, with 57% according to Juliao *et al*⁽¹⁰⁾ and 58% in the series by García del Risco *et al*⁽¹²⁾. In the latter, overt obscure bleeding was present in 68% and occult bleeding in 32%⁽¹²⁾, without discriminating the VCE findings in these patients with anemia without overt bleeding, who are the subject of this study. However, one barrier is that despite being a non-invasive method and having a low rate of adverse events, it represents a high cost. So, this resource is not available in many low- and middle-income countries.

MATERIALS AND METHODS

Study design

This descriptive, observational, retrospective study included all patients over 18 years of age with an indication for VCE due to iron-deficiency anemia between January 2011 and December 2019. Outpatient and inpatient procedures were added. Patients with overt gastrointestinal bleeding were excluded. All patients had negative ileocolonoscopy, esophagogastroduodenoscopy, and positive fecal occult blood test. In addition to demographic variables and VCE findings, we collected information from paraclinical tests, including hemoglobin, iron, and ferritin levels, comorbidities, and drug history, such as nonsteroidal anti-inflammatory drugs (NSAIDs), antiplatelet drugs, or anticoagulants during the study or within 90 days prior.

VCE procedure

Examinations were performed with the VCE Pillcam SB2 and SB3 (Medtronic). The procedure began by administering the capsule after an 8-hour fast⁽¹³⁾, previously prepared with two sachets of polyethylene glycol diluted in two liters of water^(14,15). At four hours, the patient was allowed to have a light meal. After eight hours, or the time required for the VCE to achieve a cecal image, the recorder was turned off, and the images were downloaded using Rapid Reader software. Three gastroenterologists with training and experience in interpreting VCE performed the assessment.

The VCE findings were interpreted according to the degree of clinical relevance for the final diagnosis, according to Saurin's classification proposal: No potential of bleeding (P0) or absence of lesions; low/uncertain risk of bleeding (P1), including red spots, lymphangiectasia, phlebectasias, erosions, xanthomas, nodular lymphoid hyperplasia; and high bleeding potentials (P2), such as angiectasias, tumors, or ulcers⁽¹⁶⁾. VCE retention was established as non-expulsion within 15 days of performing the VCE⁽¹⁷⁾.

Statistical analysis

Demographic variables are presented as percentages and frequencies; quantitative variables are means with standard deviations ($\pm SD$) in normal distribution and continuous variables and median with interquartile range (IQR) for non-normal distribution variables. We grouped the categorical variables into absolute and relative frequencies, measured in percentages for their description. The Chi² test or Fisher's exact test, as necessary, was used to compare the distribution of qualitative variables, such as lesion grades according to capsule type and age range. We considered a p -value < 0.05 statistically significant. Analyses were performed using STATA 15.0 software. (Statistic Software. College Station, TX: Stata Corp LP).

Ethical considerations

The institutional ethics committee approved the project. Informed consent was obtained from all participants to perform the procedures, following the privacy and reliability principles in patient identification.

RESULTS

Between January 2011 and December 2019, 490 VCEs (PillCamSB2 - SB3) were performed at the institution. We analyzed 155 studies, indicating iron-deficiency anemia of unexplained cause in 153 patients. The mean age was

about 60 years. The female sex represented two-thirds of the population under study; 90% of the studies were outpatient. The primary comorbidities of our patients were cardiovascular, high blood pressure, and gastrointestinal, while one in seven subjects had no medical history. Drug history was not documented in all medical records. Still, among those that documented it ($n = 117$), the most common were antiplatelets (acetylsalicylic acid [ASA] or clopidogrel), followed by oral anticoagulants and heparins. The general characteristics of the patients are shown in **Table 1**.

Table 1. General characteristics of the sample ($N = 155$). Comorbidities ($N = 126$) or drug history ($N = 117$) were not reported in all records

Age (years)	
- Mean (SD)	59.6 (16.8)
- Range	21-88
- Median (IQR)	62 (47-73)
Women (%)	106 (68.4 %)
Area	
- Inpatient (%)	17 (10.9 %)
- Outpatient (%)	138 (89.1 %)
Comorbidities ($N = 126$)	
- Cardiovascular	23 (18.3 %)
- High blood pressure	16 (12.6 %)
- Gastrointestinal	14 (11.1 %)
- Diabetes	7 (5.6 %)
- Hematological/oncological	8 (6.3 %)
- Nephrological	6 (4.8 %)
- Rheumatological	3 (2.4 %)
- Chronic liver disease	2 (1.6 %)
- Other	5 (4.0 %)
Drugs ($N = 117$)	
- Neither	82 (70.1 %)
- Antiplatelets	18 (15.4 %)
- Anticoagulants	6 (5.1 %)
- Heparins	4 (3.4 %)
- Anticoagulants and antiplatelets	2 (1.7 %)
- NSAIDs and antiplatelets	2 (1.7 %)

NSAID: Nonsteroidal anti-inflammatory drug; SD: Standard deviation; IQR: Interquartile range.

The VCEs used were the Pillcam SB3 type in 70 (45.2%) studies. The unobstructed view was achieved in 153 (98.7%), with a mean small bowel transit time of 233 minutes (SD of 117 minutes). Positive findings were identified in 114 (73.6%) procedures. The most frequent lesions were of a vascular etiology, followed by inflammatory and neoplastic causes. Stenosis was found during VCE transit in six cases (3.8%), with retention in four patients (2.6%).

Potential bleeding lesions, characterized as P2 lesions according to the Saurin classification, were found in 53 (34.2%) VCEs. According to the type of VCE, there were

statistically significant differences in the positive findings in the Pillcam SB3 VCE (84.2%) compared to the Pillcam SB2. According to the lesion grade of Saurin classification, the P0 was 32 (37.7%) with Pillcam SB2 and only eleven with SB3 (15.7%) (p 0.0024). P1 lesions were found in 26 (30.6%) with Pillcam SB2 and 33 with SB3 (47.1%) (p 0.0346). In the P2 lesions, there were no statistically significant differences (p 0.4823) in the Pillcam SB2; they were found in 27 (31.8%) VCEs, compared to SB3. Lesions were identified in 26 (37.1%) studies, highlighting a poor view in only two (1.3%) of the Pillcam SB2-type VCEs. No lesions were detected in the latter, but it does not interfere with these findings.

In 63 VCEs (40.6%), flat-looking lesions were identified as angiectasias, lymphangiectasias, and macules. Protruding lesions were found in 27 studies (17.3%); nodules were the most frequent, followed by tumors. Excavated lesions were present in 46 (29.7%). The most frequent type was erosions, followed by ulcers. Of the vascular lesions, the most frequent were angiectasias in 33 studies, followed by ulcers and tumors (**Figure 1** and **Table 2**).

In elderly patients, angiectasias were identified in 26.5% and tumors in 7.2%; ulcers were more frequent in those under 60 years old. P2 lesions with bleeding potential occurred in 42.2% of patients over 60 years of age, with a statistically significant difference (**Table 3**). Protruding lesions interpreted as tumors were identified in seven (4.5%) VCEs. Of these studies, four patients underwent institutional enteroscopy and biopsy of the lesions, with histopathological findings in two patients: One with moderately differentiated adenocarcinoma and the other with Hodgkin's lymphoma. One patient had a lesion that corresponded to lymphangiectasia.

The hemoglobin value within three months before or after the VCE was reported in 64 medical records, with an average of 9 g/dL. Eight patients had normal hemoglobin, according to the WHO definition. Just over half of these patients (33) presented with moderate anemia, defined by a hemoglobin range between 7.0 and 9.9 g/dL in 33 (21.3%), while six had severe anemia (less than 7 g/dL). In these patients with moderate to severe anemia, P1 and P2 lesions, according to the Saurin classification, were found in 29 (51.7%) VCEs. Ferritin level was documented in 20 patients, with a mean value of 30.2 ng/mL (7.9-89.0), and the iron level in 21 patients, with a mean of 22 µg/dL (15.7-27.0 µg/dL).

DISCUSSION

Obscure gastrointestinal bleeding is classified as overt bleeding if there is evidence of bleeding (hematemesis, melena, or hematochezia) or occult bleeding, defined by iron-deficiency anemia or persistently positive fecal occult

blood. Many of these patients pose a diagnostic challenge and require other assessment methods, such as VCE, to identify lesions in the small bowel, which are not within the scope of upper endoscopy or colonoscopy. Unexplained iron-deficiency anemia is a frequent reason for referral to gastroenterology to identify the lesion responsible for bleeding because its recurrence has high morbidity, requires a transfusion, and can lead to mortality.

Due to the complete examination of the entire mucosa of the small bowel in the VCE, the diagnostic assessment has been extended to patients with occult gastrointestinal bleeding, which has allowed identifying the cause in many patients with unexplained iron-deficiency anemia⁽¹⁸⁾. The diagnostic yield in various studies has proven superior to other methods in identifying the source of bleeding. In a meta-analysis of 14 prospective studies in 396 patients with occult gastrointestinal bleeding, VCE was found to have a better diagnostic yield than enteroscopy (56% vs. 28%, $p < 0.00001$) and other radiological studies of the small bowel, such as barium x-ray (67% vs. 8%; $p < 0.00001$).

Compared to the other tests, the number needed to diagnose (NND) in VCE was three (95% CI 2-4). The most significant use was noted in vascular lesions, 36% in VCE compared to 20% in enteroscopy⁽¹⁹⁾. In this study, the most frequent lesions identified were of a vascular etiology in 44 (28.4%) VCEs, specifically in patients with unexplained iron-deficiency anemia without overt bleeding.

Some series have evaluated the diagnostic yield of VCE in overt and occult obscure gastrointestinal bleeding. Chronic anemia was identified in 41% of the patients, as in the series of 100 patients reported by Mosquera *et al* in a tertiary referral center⁽²⁰⁾, without determining the diagnostic yield in patients with unexplained iron-deficiency anemia, which is the subject matter of this study.

A recent retrospective study on 118 patients evaluated the impact of VCE on iron-deficiency anemia; it was diagnosed in 49%. Small bowel lesions were more frequent in those over 60 years of age (60%) compared to 34%, attributable to the higher frequency of angiectasias and inflammatory causes in those under 60, as described in this study,

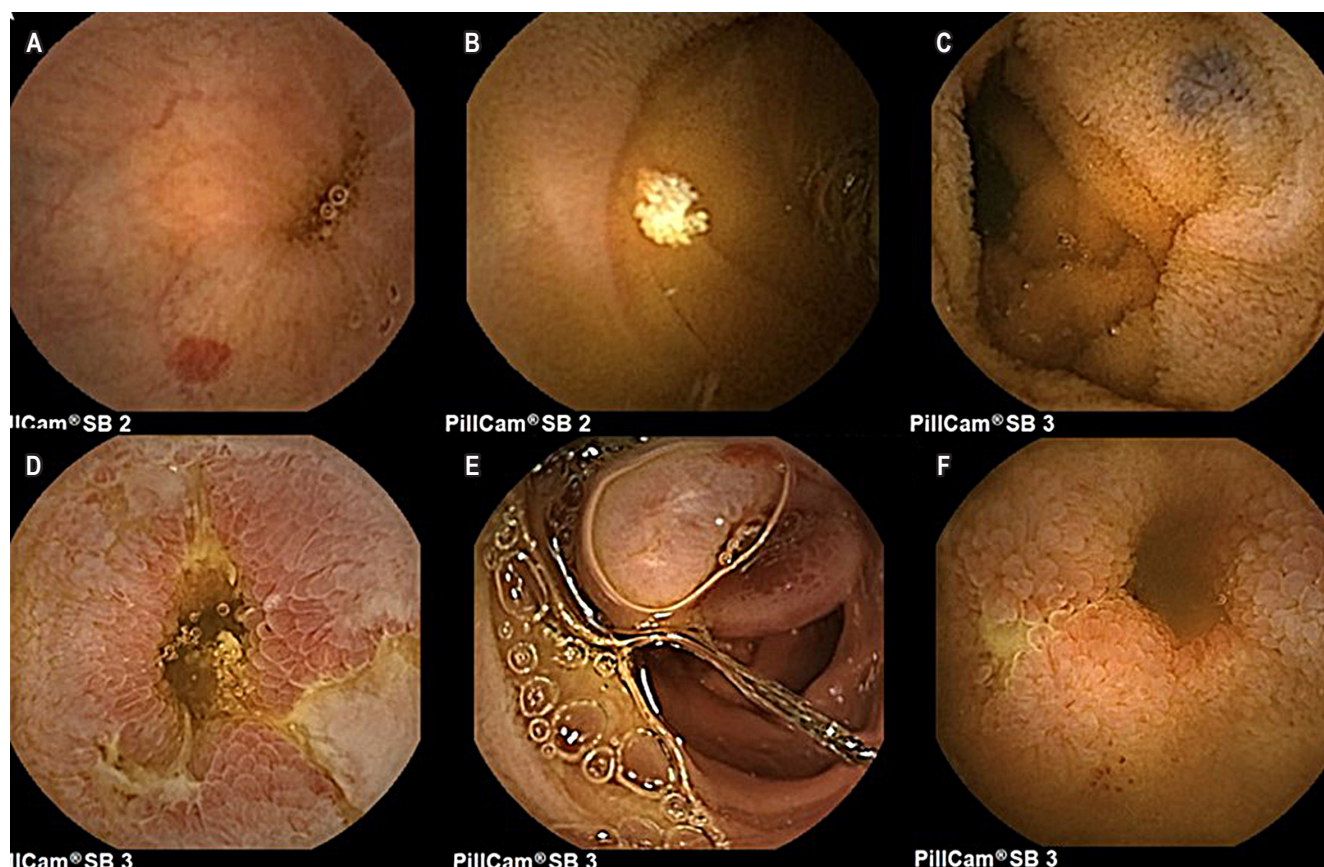

Figure 1. VCE images in patients with unexplained iron-deficiency anemia. **A.** Angiectasias. **B.** Lymphangiectasia. **C.** Phlebectasia. **D.** Fibrin-covered ulcers. **E.** Tumor. **F.** Stenosis. Source: Authors' images.

Table 2. General findings on VCE in patients with unexplained iron-deficiency anemia (N = 155)

Capsule type	
- Pillcam SB2	85 (54.8 %)
- Pillcam SB3	70 (45.2 %)
View	
- Adequate	85 (54.8 %)
- Moderate	68 (43.9 %)
- Inadequate	2 (1.3 %)
Small bowel transit	
- Mean (SD)	233 min (117)
- Rank	42-573 min
- Median (IQR)	210 (144-271)
Small bowel lesions	
- Yes	114 (73.6 %)
- No	41 (26.4 %)
Type of lesion	
- None	41 (26.4 %)
- Vascular	44 (28.4 %)
- Inflammatory	33 (21.3 %)
- Lymphangiectasia	14 (9.1 %)
- Neoplastic	7 (4.5 %)
- Xanthoma	10 (6.4 %)
- Diverticulum	2 (1.3 %)
- Nodular lymphoid hyperplasia	1 (0.7 %)
Lumen	
- Normal	149 (96.2 %)
- Stenosis	6 (3.8 %)
Mucous membrane	
- Erythematous	26 (16.8 %)
- Pallor	21 (13.5 %)
- Nodular	3 (1.9 %)
- Normal	105 (67.8 %)
Flat lesions	
- None	92 (59.4 %)
- Angiectasia	33 (21.3 %)
- Lymphangiectasia	17 (10.9 %)
- Spot	9 (5.8 %)
- Phlebectasia	4 (2.6 %)
Protruding lesions	
- None	128 (82.6 %)
- Nodules	14 (9.0 %)
- Mass/tumor	7 (4.5 %)
- Polyp	6 (3.9 %)
Excavated lesions	
- None	109 (70.3 %)
- Erosion	28 (18.1 %)
- Ulcer	14 (9.0 %)
- Thrush	2 (1.3 %)
- Diverticulum	2 (1.3 %)
Grade of lesion (Saurin classification)	
- P0	43 (27.7 %)
- P1	59 (38.1 %)
- P2	53 (34.2 %)

Table 3. Positive findings on VCE according to age group

	< 60 years N = 72 n (%)	≥ 60 N = 83 n (%)	P-value
Angiectasias	11 (15.3)	22 (26.5)	0.0885
Ulcers	7 (9.7)	6 (7.2)	0.5764
Tumor	1 (1.4)	6 (7.2)	0.1231
Lesion grade			
- 0	21 (29.2)	22 (26.5)	0.7121
- 1	33 (45.8)	26 (31.3)	0.0635
- 2	18 (25.0)	35 (42.2)	0.0246

with evidence of statistically significant P2 lesions in those over 60⁽²¹⁾. Some studies have described a higher frequency of iron-deficiency anemia in patients older than 50 years (OR 1.6; $p = 0.002$; 95% CI 1.2-2.2), more comorbidities, and transfusion requirements⁽²²⁾.

Angiectasias are among the most common causes of iron deficiency anemia in the elderly with comorbidities, such as kidney disease or chronic liver disease, followed by NSAID-induced inflammation⁽²³⁾. The higher performance of VCE has been found in patients older than 75 years compared to a younger population (51.47% vs. 42.76%; $p 0.002$)⁽²⁴⁾. Another study, which assessed the predictive factors of positive VCE findings in patients with iron-deficiency anemia, found an association between male sex (OR 3.93; 95% CI 1.57-9.86), age (OR 1.03; 95% CI 1.0-1.06), and hemoglobin levels less than 9 g/dL (OR 0.73; 95% CI 0.57-0.94)⁽²⁵⁾.

In their study of 109 patients with unexplained iron-deficiency anemia who underwent VCE, Contaldo *et al* documented small bowel lesions in 73.4% of patients, with multiple lesions in 17.5%. The consumption of NSAIDs was associated with lesions (OR 1.13; 95% CI 1.02-1.31; $p 0.049$). The intake of anticoagulants was not statistically significant (OR 3.38; 95% CI 0.73-15.7; $p 0.10$)⁽²⁶⁾.

This study showed positive VCE findings in 73.5% of cases where lesions were documented, with the potential for anemia in 34.2%. More lesions were found with the type of VCE Pillcam SB3 (84.3% of the studies), with statistically significant differences in identifying P1 and P0 lesions with no potential for bleeding. There were no differences between the type of VCE in P2 lesions or with a potential for anemia.

In the literature, VCE has a diagnostic yield of 38-83% in patients with small bowel lesions, with a positive predictive value of 94-97% and a negative predictive value of

83-100% in assessing gastrointestinal bleeding. Its limitations are low specificity and false negatives in 10-36% of cases⁽⁵⁾. The main complication of VCE is retention in the small bowel⁽¹¹⁾. Our study showed stenosis during VCE transit in six patients (3.8%), with retention in four (2.6%). The occurrence was somewhat higher than in other studies, which state that it is less than 2%⁽¹⁷⁾. In a systematic review of 227 studies (a total of 22,840 procedures) by Liao *et al*, the detection rate of small bowel lesions was reported as 59.4% ($p < 0.0001$; 95% CI 56.5-62.2%), lower than in this study. The most frequent lesions were angiectasias in 50%; complications such as retention occurred in 1.4%⁽²⁷⁾.

In a retrospective study conducted by Riccioni *et al*⁽²⁸⁾ to evaluate the usefulness of VCE in 138 patients with unexplained iron-deficiency anemia, VCE identified at least one causal lesion in two out of three patients evaluated. The main findings were angiectasias, followed by jejunal or ileal microulcerations, tumors, erosive gastritis, and Crohn's disease. At the end of the follow-up period, improvement in anemia after intervention and treatment (medical, endoscopic, or surgical) was documented, with complete resolution of iron-deficiency anemia in 96% of patients. In our study, VCE identified positive findings in three out of four studies and showed lesions causing anemia in 34%. Given that these patients were admitted only for the procedure, we could not review their complete medical records, preventing the possibility of assessing the subsequent follow-up of the interventions and treatments performed.

The limitations of our study are retrospective, so it was not possible to tell the patient to stop treatment with NSAIDs prior to the VCE.

CONCLUSIONS

With the results obtained in this work, we can conclude that VCE is a valuable tool in studying patients with unexplained iron-deficiency anemia, in whom upper and lower digestive tract lesions have been ruled out. Positive findings were identified in the midgut that explain the anemia in 34% of cases. The most frequent significant P2 lesions were vascular. These findings allow interventions and appropriate direct treatment.

Data confidentiality

The authors declare that no patient data appear in this article.

Financing

No sponsorship whatsoever was received for this article.

Conflict of interest

The authors declare no conflict of interest.

REFERENCES

1. Goddard AF, James MW, McIntyre AS, Scott BB; British Society of Gastroenterology. Guidelines for the management of iron deficiency anaemia. *Gut*. 2011;60(10):1309-16. <https://doi.org/10.1136/gut.2010.228874>
2. McLean E, Cogswell M, Egli I, Wojdyla D, de Benoist B. Worldwide prevalence of anaemia, WHO vitamin and mineral nutrition information system, 1993-2005. *Public Health Nutr*. 2009;12(4):444-54. <https://doi.org/10.1017/S1368980008002401>
3. Enns RA, Hookey L, Armstrong D, Bernstein CN, Heitman SJ, Teshima C, et al. Clinical practice guidelines for the use of video capsule endoscopy. *Gastroenterology*. 2017;152(3):497-514. <https://doi.org/10.1053/j.gastro.2016.12.032>
4. Caunedo A, Rodríguez-Téllez M, García-Montes JM, Gómez-Rodríguez BJ, Guerrero J, Herreras JM Jr, et al. Usefulness of capsule endoscopy in patients with suspected small bowel disease. *Rev Esp Enferm Dig*. 2004;96(1):10-21. <https://doi.org/10.4321/S1130-01082004000100003>
5. Koffas A, Laskaratos FM, Epstein O. Non-small bowel lesion detection at small bowel capsule endoscopy: A comprehensive literature review. *World J Clin Cases*. 2018;6(15):901-7. <https://doi.org/10.12998/wjcc.v6.i15.901>
6. Pérez-Cuadrado-Robles E, Pinho R, Gonzalez B, Mão-de-Ferro S, Chagas C, Esteban Delgado P, et al. Small bowel enteroscopy - A joint clinical guideline from the Spanish and Portuguese small bowel study groups. *Rev Esp Enferm Dig*. 2020;112(4):309-18. <https://doi.org/10.17235/reed.2020.7020/2020>
7. Pérez-Cuadrado-Robles E, Esteban-Delgado P, Martínez-Andrés B, Zamora-Nava LE, Rodrigo-Agudo JL, Chacón-Martínez S, et al. Diagnosis agreement between capsule endoscopy and double-balloon enteroscopy in obscure gastrointestinal bleeding at a referral center. *Rev Esp Enferm Dig*. 2015;107(8):495-500. <https://doi.org/10.17235/reed.2015.3665/2015>
8. Cañadas Garrido R, Rincón Sánchez RA, Costa Barney VA, Roa Ballester PA, Espinosa Martínez CA, Pinzón Arenas DF, et al. Concordancia diagnóstica entre la videocápsula endoscópica y enteroscopia mono y de doble balón en la hemorragia de intestino delgado en un hospital de alta

- complejidad en Bogotá, Colombia. *Rev Gastroenterol Mex.* 2021;86(1):51-8.
<https://doi.org/10.1016/j.rgm.2020.03.004>
9. Min YW, Chang DK. The role of capsule endoscopy in patients with obscure gastrointestinal bleeding. *Clin Endosc.* 2016;49(1):16-20.
<https://doi.org/10.5946/ce.2016.49.1.16>
 10. Juliao Baños F, Muñoz Ortiz E, Yepes Delgado CE. Rendimiento diagnóstico y hallazgos de cápsula endoscópica en pacientes con sangrado digestivo de origen oscuro en el Hospital Pablo Tobón Uribe en Medellín - Colombia. *Rev Col Gastroenterol.* 2013;28(2):114-23.
 11. González-Suárez B, Galter S, Balanzó J. Cápsula endoscópica: fundamentos y utilidad clínica. *Cir Esp.* 2007;81(6):299-306.
[https://doi.org/10.1016/S0009-739X\(07\)71328-3](https://doi.org/10.1016/S0009-739X(07)71328-3)
 12. García del Risco F, Arrieta López E. Rendimiento diagnóstico y hallazgos con la cápsula endoscópica en pacientes con sangrado digestivo de origen oscuro en la Clínica Universitaria San Juan de Dios en Cartagena, Colombia. *Rev Col Gastroenterol.* 2014;29(2):101-11.
 13. Pons Beltrán V, Carretero C, González-Suárez B, Fernández-Urien I, Muñoz-Navas M. Intestinal preparation prior to capsule endoscopy administration. *World J Gastroenterol.* 2008;14(37):5773-5.
<https://doi.org/10.3748/wjg.14.5773>
 14. Pons Beltrán V, González Suárez B, González Asanza C, Pérez-Cuadrado E, Fernández Díez S, Fernández-Urien I, et al. Evaluation of different bowel preparations for small bowel capsule endoscopy: A prospective, randomized, controlled study. *Dig Dis Sci.* 2011;56(10):2900-5.
<https://doi.org/10.1007/s10620-011-1693-z>
 15. Rodina J, Derovs A, Derova J, Pokrotnieks J. The small bowel video capsule endoscopy - Ten years' experience in Latvia. *Eksp Klin Gastroenterol.* 2016;(11):39-47.
 16. Saurin JC, Delvaux M, Gaudin JL, Fassler I, Villarejo J, Vahedi K, et al. Diagnostic value of endoscopic capsule in patients with obscure digestive bleeding: blinded comparison with video push enteroscopy. *Endoscopy.* 2003;35(7):576-84.
<https://doi.org/10.1055/s-2003-40244>
 17. Spada C, McNamara D, Despott EJ, Adler S, Cash B, Fernández-Urien I, et al. Performance measures for small-bowel endoscopy: A European society of gastrointestinal endoscopy (ESGE) quality improvement initiative. *United European Gastroenterol J.* 2019;7(5):614-41.
<https://doi.org/10.1177/2050640619850365>
 18. Apostolopoulos P, Liatsos C, Gralnek IM, Giannakouloupoulou E, Alexandrakis G, Kalantzis C, et al. The role of wireless capsule endoscopy in investigating unexplained iron deficiency anemia after negative endoscopic evaluation of the upper and lower gastrointestinal tract. *Endoscopy.* 2006;38(11):1127-32.
<https://doi.org/10.1055/s-2006-944736>
 19. Triester SL, Leighton JA, Leontiadis GI, Fleischer DE, Hara AK, Heigh RI, et al. A meta-analysis of the yield of capsule endoscopy compared to other diagnostic modalities in patients with obscure gastrointestinal bleeding. *Am J Gastroenterol.* 2005;100(11):2407-18.
<https://doi.org/10.1111/j.1572-0241.2005.00274.x>
 20. Mosquera-Klinger GA, Camargo Trillos J, Gómez Ramírez LA, Bustamante Duque M, Carvajal Gutiérrez JJ. Experiencia con videocápsula endoscópica en el estudio y diagnóstico de enfermedades del intestino delgado en un hospital de alta complejidad en Medellín, Colombia. *Rev Colomb Gastroenterol.* 2018;33(4):386-92.
<https://doi.org/10.22516/25007440.223>
 21. Xavier S, Magalhães J, Rosa B, Moreira MJ, Cotter J. Impact of small bowel capsule endoscopy in iron deficiency anemia: Influence of patient's age on diagnostic yield. *Arq Gastroenterol.* 2018;55(3):242-6.
<https://doi.org/10.1590/s0004-2803.201800000-61>
 22. Sidhu PS, McAlindon ME, Drew K, Sidhu R. The utility of capsule endoscopy in patients under 50 years of age with recurrent iron deficiency anaemia: Is the juice worth the squeeze? *Gastroenterol Res Pract.* 2015;2015:948574.
<https://doi.org/10.1155/2015/948574>
 23. Muhammad A, Vidyarthi G, Brady P. Role of small bowel capsule endoscopy in the diagnosis and management of iron deficiency anemia in elderly: A comprehensive review of the current literature. *World J Gastroenterol.* 2014;20(26):8416-23.
<https://doi.org/10.3748/wjg.v20.i26.8416>
 24. Pérez-Cuadrado-Robles E, Zamora-Nava LE, Jiménez-García VA, Pérez-Cuadrado-Martínez E. Indicaciones y rendimiento diagnóstico de la cápsula endoscópica en el anciano. *Rev Gastroenterol Mex.* 2018;83(3):238-44.
<https://doi.org/10.1016/j.rgm.2017.08.004>
 25. Olano C, Pazos X, Avendaño K, Calleri A, Ketzoian C. Diagnostic yield and predictive factors of findings in small-bowel capsule endoscopy in the setting of iron-deficiency anemia. *Endosc Int Open.* 2018;6(6):688-93.
<https://doi.org/10.1055/a-0593-5915>
 26. Contaldo A, Losurdo G, Albano F, Iannone A, Barone M, Ierardi E, et al. The spectrum of small intestinal lesions in patients with unexplained iron deficiency anemia detected by video capsule endoscopy. *Medicina (Kaunas).* 2019;55(3):59-68.
<https://doi.org/10.3390/medicina55030059>
 27. Liao Z, Gao R, Xu C, Li ZS. Indications and detection, completion, and retention rates of small-bowel capsule endoscopy: A systematic review. *Gastrointest Endosc.* 2010;71(2):280-6.
<https://doi.org/10.1016/j.gie.2009.09.031>
 28. Riccioni ME, Urgesi R, Spada C, Cianci R, Pelecca G, Bizzotto A, et al. Unexplained iron deficiency anaemia: Is it worthwhile to perform capsule endoscopy? *Dig Liver Dis.* 2010;42(8):560-6.
<https://doi.org/10.1016/j.dld.2010.01.023>