

Case report

doi: <http://dx.doi.org/10.22265/acnef.4.2.218>

PTLD in a kidney receptor: case report

Enfermedad linfoproliferativa en el injerto renal. Reporte de un caso y revisión de la literatura

Martha Patricia Rodríguez Sánchez^{1,2*}, Paola Karina García Padilla^{1,2}, Kateir Mariel Contreras^{1,2}, Camilo Alberto González González^{1,2}, Sofía Puentes²

¹Hospital Universitario San Ignacio, Departamento de Medicina Interna, Bogotá D.C, Colombia

²Pontificia Universidad Javeriana, Facultad de Medicina, Bogotá D. C, Colombia

Abstract

Posttransplant Lymphoproliferative Disorders (PTLDs) occur in 3 to 10% of adults with solid organ transplant (SOT). It has been associated with Epstein Barr Virus (EBV) infection. Differential diagnostics of PTLD from rejection or viral infection is difficult when the tumor infiltrates the graft, because the clinical and histopathological findings are similar. We report a case of patient with chronic kidney disease due to Ig M glomerulonephritis with cadaveric donor kidney transplantation who presented proteinuria and decreased glomerular filtration rate, with a solid mass at renal graft and confirmatory histology of polymorphic renal transplant lymphoproliferative disorder (PTLD), VEB positive, and CD 20 positive. The patient was treated with rituximab 375 mg / m² weekly, four doses, followed by chemotherapy with cyclophosphamide, vincristine and doxorubicin. He didn't need radiotherapy or graft nephrectomy, with complete remission at one year of follow-up and optimal graft function.

Key words: Epstein Barr Virus, kidney transplantation, rituximab, lymphoproliferative disorders.

doi: <http://dx.doi.org/10.22265/acnef.4.2.218>

Resumen

Los desórdenes linfoproliferativos postrasplante (PTLD por sus siglas en inglés: Posttransplant Lymphoproliferative disorders) se presentan en 3 a 10% de adultos con trasplante de órgano sólido (TOS). Se ha asociado a infección por Virus Epstein Barr (VEB). Es difícil diferenciar PTLD de rechazo o infección viral, porque los hallazgos clínicos e histopatológicos son muy similares. Presentamos el caso de un paciente con enfermedad renal crónica (ERC) secundaria a glomerulonefritis IgM, con trasplante renal de donante cadavérico, quien presentó proteinuria y disminución de la función renal, se le documentó una masa en el injerto renal compatible con desorden linfoproliferativo postrasplante renal de tipo polimórfico (PTLD), VEB positivo y CD 20 positivo. El tratamiento consistió en rituximab 375 mg/m² semanales, cuatro dosis, se realizó control con imágenes y se adicionó el esquema CHOP (ciclofosfamida, vincristina, doxorubicina). El paciente toleró de manera adecuada la quimioterapia, no requirió radioterapia, ni trasplantectomía y después del R-CHOP la masa disminuyó de manera significativa hasta desaparecer al año de seguimiento manteniendo función óptima del injerto renal.

Palabras clave: trastornos linfoproliferativos, trasplante renal, rituximab, virus Epstein Barr.

doi: <http://dx.doi.org/10.22265/acnef.4.2.218>



How to cite this article: Rodríguez Sánchez MP, García Padilla PK, Contreras KM, González González CA, Puentes S. Enfermedad linfoproliferativa en el injerto renal. Informe de un caso y revisión de la literatura Rev. Colomb. Nefrol. 2017;4(2): 210-216 doi: <http://dx.doi.org/10.22265/acnef.4.2.218>
Correspondence author: *Martha Patricia Rodríguez, mprs566@gmail.com

Introduction

Posttransplant lymphoproliferative disease (PTLD) represents one of the most severe complications in hematopoietic cell and solid organ transplant (SOT). The risk of occurrence is 10-20 times higher than in the general population^{1,2}. It affects 1-20 % of patients with SOT^{2,3}. Incidence is 0.7-2.9 % in kidney transplant^{1,3}, being higher in intestine, pancreas and lung transplantation (4-7 %)^{1,3}. It is characterized by the uncontrolled production of B lymphocytes and, less frequently, T lymphocytes^{3,4}. There are associated risk factors, such as Caucasian race, primary infection with the Epstein Barr virus (EBV), use of antilymphocyte antibodies in induction therapy, coinfection with cytomegalovirus (CMV), antiviral therapy, graft rejection and previous dialysis^{2,5}. PTLD during the first year of transplantation, or early occurrence, is the most frequent form (up to 40 %) and can be associated with positive CD20. It originates in B cells, where the role of the virus is uncertain⁶. The late form, or monomorphic type, appears after the first year of transplantation, is EBV negative, originates in T and natural killer cells, and has a worse prognosis⁷. Differentiating PTLD from episodes of rejection or viral infection is difficult when the tumor infiltrates the graft because the clinical and histopathological findings are very similar. It is more frequent in children with aggressive immunosuppression who have not had infection with EBV⁸.

The lymphoproliferative alterations are classified into benign hyperplasia, where there is diffuse proliferation of mononuclear cells with preserved tissue; polymorphic type PTLD, characterized by lymphocytes in different phases of differentiation, tissue damage and areas of necrosis; monomorphic type, where the tissue has neoplastic transformation; and, finally, classical Hodgkin's lymphoma^{7,9,10}. PTLD arising from B cells is identified with CD20 stain-

ing. The reduction of immunosuppression is the first line of treatment in early polymorphic PTLD⁹.

Remission after treatment with CHOP (cyclophosphamide, doxorubicin, vincristine and prednisolone) chemotherapy reaches 75 %, and is higher when radiotherapy or tumor removal is performed. Mortality is 40-70 % at 5 years^{8,9}.

We are reporting the case of a patient with a mass in the transplanted kidney compatible with CD20-positive and EBV-positive polymorphic PTLD, who received treatment with R-CHOP, showing good response and favorable clinical evolution.

Description of the clinical case

The patient is a 38-year-old man with a diagnosis of chronic kidney disease (CKD) secondary to IgM glomerulonephritis, on hemodialysis for 9 years. He received a transplant from a deceased donor in January 2008, intermediate risk for CMV, IgG serology for donor/recipient EBV positive. He received induction with basiliximab and maintenance therapy with cyclosporine, maintaining serum C2 levels as recommended in those years, as well as mycophenolate mofetil 2,000 mg a day and prednisolone 5 mg a day. The average creatinine during the first year was 1.3 mg/dL. Three months after transplantation, he exhibited proteinuria of 1.2 g/day. Thus, he underwent renal biopsy, finding acute tubular necrosis, without evidence of other alterations. However, proteinuria persisted, and a new renal biopsy was performed, finding transplant glomerulopathy and plasmacytic infiltrate, without viral inclusions or acute cellular or humoral rejection; immunosuppression was optimized, and follow-up was continued. Fifteen months post-transplant, he presented abdominal and graft pain; Doppler ultrasound of the graft showed a hypoechoic, heterogeneous mass

with irregular morphology of well-defined contours (49.7 x 37 x 33.3 mm) with some vascular structures in its interior. At the moment, he had proteinuria of 9 gr/24 hours. The study was completed with abdominal scan (**Figure 1**) that confirmed the finding of a hypodense mass of 40 x 48 x 40 mm, dependent on the lower pole of the renal graft. A biopsy of the lesion was performed, showing an interstitial mononuclear inflammatory infiltrate that permeated some renal tubules with abundant eosinophils, and, in other fragments, tumor lesion composed of plas-

ma cells, lymphocytes with prominent nucleoli, and few macrophages. Immunohistochemistry showed abundant CD20-positive B cells, intermixed with CD3-positive T lymphocytes, CD30-positive and some EBV- positive activated immunoblasts. This was associated with chronic interstitial tubule nephritis and nephropathy mediated by incipient immune complexes. Plasmacytes with polyclonal expression and light kappa and lambda chains were identified, findings compatible with a diagnosis of EBV-positive polymorphic PTLD, (**Figure 2**).

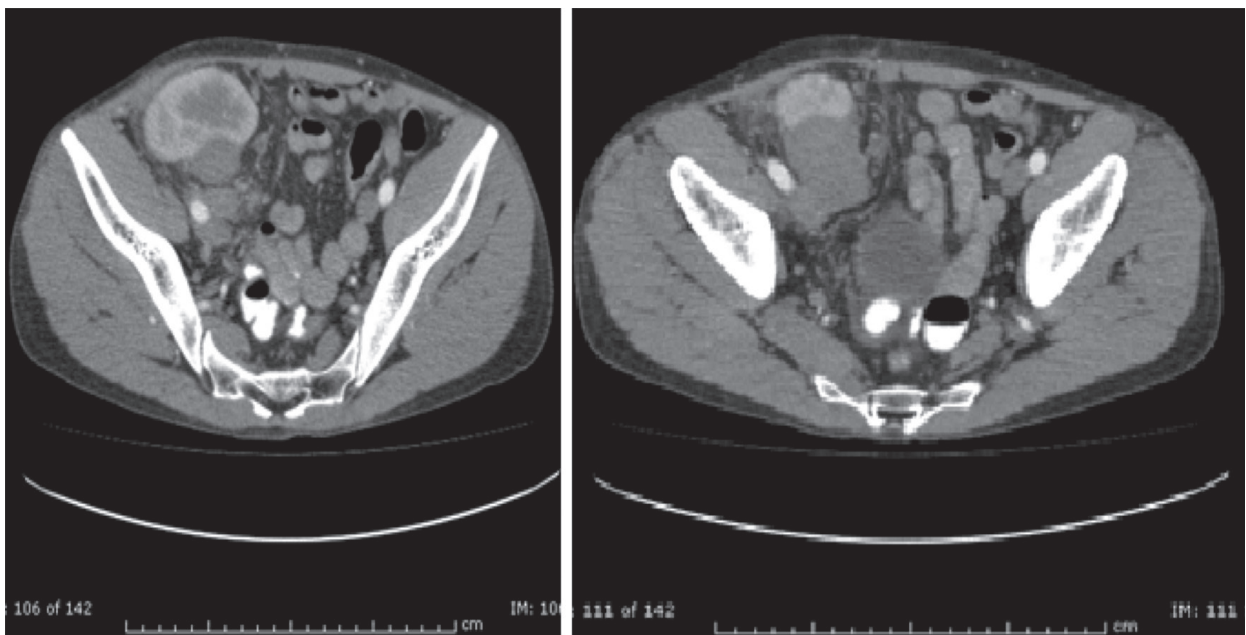

Figure 1. Abdomen CAT scan with contrast

Renal graft in the right iliac fossa, normal size, 50x48x40 mm hypodense mass of lobulated contour, located in front of the iliac vessels, dependent on the lower pole of this kidney, compatible with neoplastic lesion of the renal graft.

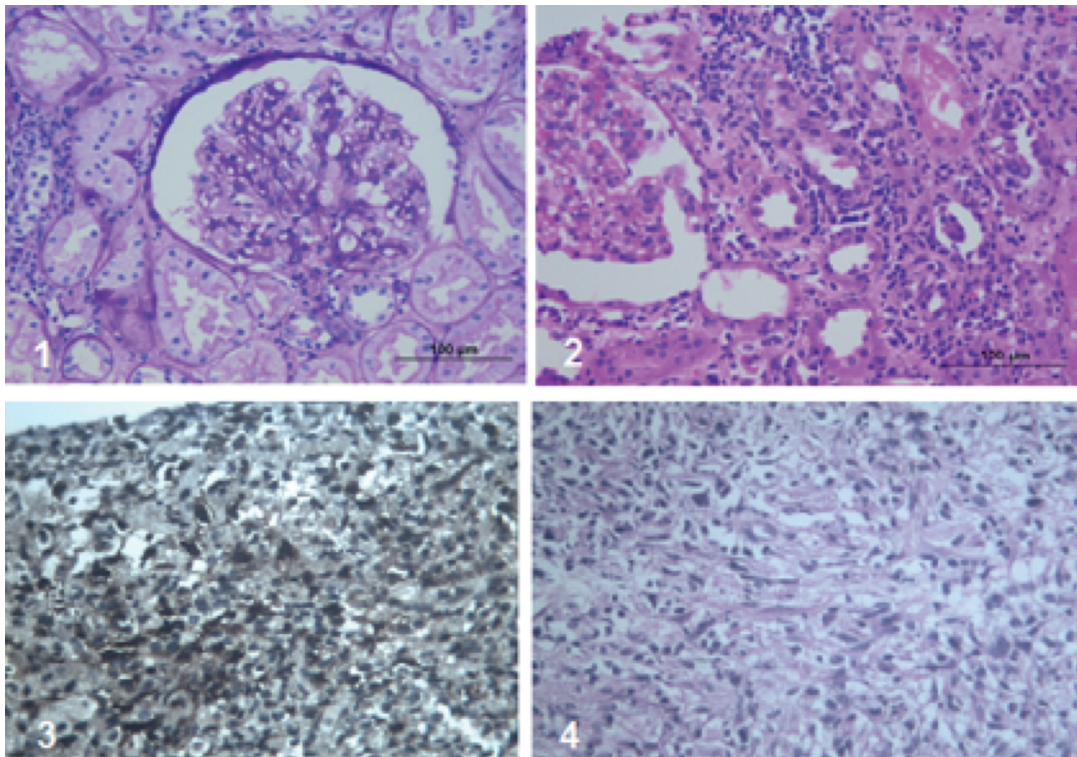

Figure 2. Bases of the renal graft

Immunoperoxidase stains in the tumor lesion

1. Plasmocytes with polyclonal expression, light Kappa and Lambda chains.
2. CD20-positive B cells.
3. CD3-positive T lymphocytes.
4. CD30-positive and EBV-positive activated immunoblasts.

Initial treatment consisted in decreasing immunosuppression, interrupting ciclosporin, and starting sirolimus. Mycophenolate mofetil was reduced to 1,000 mg/day and subsequently to 500 mg/day. He was assessed by hematology, which started rituximab 375 mg/m² weekly, four doses. The control images showed a decrease in the mass by only 20 %, so CHOP (cyclophosphamide, vincristine, doxorubicin and prednisolone) treatment was given for 6 cycles.

Evolution of the patient was favorable. Proteinuria and dyslipidemia persisted, with no haematuria and stable renal function. He adequately tolerated

chemotherapy, did not require radiotherapy, nor nephrectomy of the transplant and, after treatment, the mass decreased significantly until disappearing at one year of follow-up. The patient progressed satisfactorily, with disappearance of the mass, creatinine of 1.0 mg/dL and proteinuria lower than 500 mg/day. The SCAN PET report, at the end of the treatment, was normal.

Discussion

The case presented shows early EBV positive PTLT, with intermediate risk for CMV infection.

Two biopsies of the transplanted kidney were performed due to proteinuria and hematuria, which were not compatible with malignancy. The second biopsy showed severe interstitial plasmocytic infiltration; therefore, studies were requested for infection with polyomaviruses, which were negative. He received universal prophylaxis with valganciclovir for CMV for 3 months.

A risk factor clearly related to PTLT is the degree of immunosuppression. However, the patient had a low immunological risk, basiliximab was used for induction and the most frequent association is thymoglobulin, which the patient never received. The ciclosporin levels were between 900 and 1,300 ng/mL during the first 3 months, which does not correlate with deep immunosuppression.

As published in the literature, the treatment of PTLT must be individualized and depends on the aggressiveness of the tumor, histological changes, the serological status of EBV, and the location of the tumor lesion. All these aspects were considered when deciding upon the treatment scheme that would be indicated to the patient.

The decrease in immunosuppression is the first line of treatment in patients with less aggressive polymorphic PTLT, due to the good prognosis⁹. The literature has documented that, even in less aggressive cases, the reduction of immunosuppression may be insufficient⁴. In this patient, the response to reduced immunosuppression was inadequate; the positivity of histological stains for CD3, CD20, CD30 and EBV justified the addition of rituximab, without reaching a decrease in the mass either, so CHOP chemotherapy was added. There is no clear recommendation regarding the joint management of rituximab and CHOP, but the truth is that it can be administered concomitantly or sequentially with similar results¹¹.

The finding of atypical lymphoid cells supports the diagnosis of PTLT. However, the histological findings are very varied, and it is very difficult to di-

fferentiate PTLT from infection, rejection or hypersensitivity associated with drugs⁹.

Sometimes, it is necessary to perform radiotherapy or surgery¹. The patient did not present a mass effect, nor severe compromise of renal function, so these interventions were not required. On the other hand, there seems to be a relationship between the appearance of PTLT and immunosuppression with tacrolimus. The patient was under treatment with cyclosporine and, upon diagnosis of PTLT, immunosuppression was changed to sirolimus despite proteinuria, and 25 % of the dose of mycophenolate mofetil was maintained as recommended by many studies^{11,12}. The literature is unclear on how much to reduce the dose of immunosuppressants; critically ill patients should receive minimal doses or even be treated free of immunosuppression and maintain prednisolone at a dose of 7.5 to 10 mg/day¹³. In less severe cases, the dose of the calcineurin inhibitor could be reduced to 50 %, and two weeks later another reduction of 50 % can be made, while mycophenolate or azathioprine can be suspended¹⁴. Antiviral therapy is recommended by many authors in children with PTLT; its usefulness in adults is controversial¹³.

Rituximab is a chimeric anti-CD20 monoclonal antibody with potent B cell depleting activity. It was initially used for the treatment of follicular lymphoma. It has been effective in the treatment of PTLT, has improved survival, and is considered a second-line drug in PTLT. The dose is 375 mg/m²/weekly, for four doses, and monotherapy is used in SOT receptors that do not respond to the reduction of immunosuppression in the absence of circulating CD20¹². Rituximab does not restore the specific immunity of the T cell against EBV, which explains why PTLT can recur at 4-8 months of follow-up¹⁵. Rituximab has been used with sirolimus to improve patient and graft survival¹⁵.

Tsai DE and colleagues analyzed 42 patients with PTLT. The favorable response in reducing immunosuppression was determined by the normal value

of LDH and the viral load with respect to the baseline. The overall response rate was 44 % and the one-year survival rate was 67 %, the relapse rate was 21 % and the rejection rate was 22 %¹⁶. CHOP (cyclophosphamide, doxorubicin, vincristine and prednisolone) based chemotherapy has shown remission of PTLT in 75 % of cases¹⁷. Penn conducted a retrospective study in Israel, which showed that 5-year survival is less than 5 % in patients treated with monochemotherapy, unlike treatments such as CHOP and Pro MACE - CytABOM (cyclophosphamide, doxorubicin, etoposide, prednisone, bleomycin, cytarabine, vincristine, methotrexate and leucovorin), showing remission close to 75 %¹⁷.

Radiation therapy and/or surgery is effective when the PTLT causes mass effect, pain or bleeding, or when the graft is affected by the tumor, in which case additional systemic treatment is required^{1,17}.

The response was adequate, with no deterioration of renal function and a decrease in the size of the mass. Some studies have found an increase in episodes of rejection by reducing immunosuppression; the patient did not have this complication. The possibility of relapse is variable, close to 20%, so strict monitoring of these patients should be continued. In high-risk patients it seems to be useful to monitor the viral load for EBV.

Conclusion

The appearance of PTLT in the renal graft is rare, being more frequent in the early-onset polymorphic type. Tumor involvement at the graft level is infrequent. Different reports in the literature have shown an incidence of up to 2.9 % in patients with kidney transplantation, without precise statistics of tumor involvement in the graft due to PTLT. The primary objective of treatment is to cure the disease and concomitantly preserve the function of the graft. Our patient responded satisfactorily to the rituximab scheme together with CHOP, thus preserving the renal graft, without altering the renal function or requiring nephrectomy.

Conflict of interest

The authors expressly state that there is no conflict of interest in the preparation of this article.

Ethical disclosures

Protection of people and animals

The authors state that no human or animal experiments have been performed for this research.

Data confidentiality

The authors state that no patient data is included in this article.

Right to privacy and informed consent

The authors state that no patient data is included in this article.

References

1. Jagadeesh D, Woda BA, Draper J, Evens AM. Post transplant lymphoproliferative disorders: Risk, classification, and therapeutic recommendations. *Curr Treat Options Oncol*. 2012;13(1):122-36. Disponible en: <https://doi.org/10.1007/s11864-011-0177-x>.
2. Caillard S, Lamy FX, Quelen C, et al. Epidemiology of posttransplant lymphoproliferative disorders in adult kidney and kidney pancreas recipients: Report of the French registry and analysis of subgroups of lymphomas. *Am J Transplant*. 2012;12(3):682-93. Disponible en: <https://doi.org/10.1111/j.1600-6143.2011.03896.x>.
3. Petrara MR, Giunco S, Serraino D, Dolcetti R, De Rossi A. Post-transplant lymphoproliferative disorders: From epidemiology to pathogenesis-driven treatment. *Cancer Lett*. 2015;369(1):37-44. Disponible en: <https://doi.org/10.1016/j.canlet.2015.08.007>.
4. Tse E, Kwong Y-L. Epstein Barr virus-associated lymphoproliferative diseases: the virus as a therapeutic target. *Exp Mol Med*. 2015;47(1):e136. Disponible en: <https://doi.org/10.1038/emm.2014.102>
5. Yoon J-H, Lee S, Kim H-J, et al. Comparative analysis of post-transplant lymphoproliferative disorder after kidney transplantation versus hematopoietic stem cell transplantation. *Transpl Int*. 2014;27(7):721-32. Disponible en: <https://doi.org/10.1111/tri.12328>.
6. Taylor AL, Marcus R, Bradley JA. Post-transplant lymphoproliferative disorders (PTLD) after solid organ transplantation. *Crit Rev Oncol Hematol*. 2005;56(1 Spec No):155-67. doi:10.1016/j.critrevonc.2005.03.015
7. Morton M, Coupes B, Roberts SA, et al. Epidemiology of posttransplantation lymphoproliferative disorder in adult renal transplant recipients. *Transplantation*. 2013;95(3):470-8. Disponible en: <https://doi.org/10.1097/TP.0b013e318276a237>
8. Jha B, Mohan N, Gajendra S, et al. Prompt diagnosis and management of Epstein-Barr virus-associated post-transplant lymphoproliferative disorder and hemophagocytosis: A dreaded complication in a post-liver transplant child. *Pediatr Transplant*. 2015;19(7):E177-80. Disponible en: <https://doi.org/10.1111/petr.12558>
9. Dierickx D, Tousseyn T, Gheysens O. How I treat posttransplant lymphoproliferative disorders. *Blood*. 2015;126(20):2274-83. <https://doi.org/10.1182/blood-2015-05-615872>
10. Singavi AK, Harrington AM, Fenske TS. Post-transplant lymphoproliferative disorders. *Cancer Treat Res*. 2015;165:305-27. https://doi.org/10.1007/978-3-319-13150-4_13
11. Foran JM, Norton AJ, Micallef INM, et al. Loss of CD20 expression following treatment with rituximab (chimaeric monoclonal anti-CD20): A retrospective cohort analysis. *Br J Haematol*. 2001;114(4):881-3. Disponible en: <https://doi.org/10.1046/j.1365-2141.2001.03019.x>
12. Parker A, Bowles K, Bradley JA, et al. Management of post-transplant lymphoproliferative disorder in adult solid organ transplant recipients - BCSH and BTS Guidelines. *Br J Haematol*. 2010;149(5):693-705. Disponible en: <https://doi.org/10.1111/j.1365-2141.2010.08160.x>.
13. Birkeland S a, Andersen HK, Hamilton-Dutoit SJ. Preventing acute rejection, Epstein-Barr virus infection, and posttransplant lymphoproliferative disorders after kidney transplantation: use of aciclovir and mycophenolate mofetil in a steroid-free immunosuppressive protocol. *Transplantation*. 1999;67(9):1209-14. <https://doi.org/10.1097/00007890-199905150-00002>
14. Caillard S, Dharnidharka V, Agodoa L, Bohen E, Abbott K. Posttransplant lymphoproliferative disorders after renal transplantation in the United States in era of modern immunosuppression. *Transplantation*. 2005;80(9):1233-43. Disponible en: <https://doi.org/10.1097/01.tp.0000179639.98338.39>
15. Elstrom RL, Andreadis C, Aqui NA, et al. Treatment of PTLD with rituximab or chemotherapy. *Am J Transplant*. 2006;6(3):569-76. Disponible en: <https://doi.org/10.1111/j.1600-6143.2005.01211.x>
16. Tsai DE, Hardy CL, Tomaszewski JE, et al. Reduction in immunosuppression as initial therapy for posttransplant lymphoproliferative disorder: analysis of prognostic variables and long-term follow-up of 42 adult patients. *Transplantation*. 2001;71(8):1076-88. Disponible en: <https://doi.org/10.1097/00007890-200104270-00012>
17. Buell JF, Gross TG, Hanaway MJ, et al. Chemotherapy for posttransplant lymphoproliferative disorder: The Israel Penn International Transplant Tumor Registry Experience. *Transplantation Proceedings*. 2005;37(2):956-7. Disponible en: <https://doi.org/10.1016/j.transproceed.2004.12.124>